

Available Online at http://www.journalajst.com

Asian Journal of Science and Technology Vol. 08, Issue, 11, pp.6807-6811, November, 2017

# **RESEARCH ARTICLE**

## **CLINICAL EVALUATION OF Terminalia arjuna ON WOUND HEALING IN CAPRINE**

## \*Acharya, P. R., Aher, V. D., Gangane, G. R. and Rajurkar, S. R.

College of Veterinary and Animal Sciences, Parbhani 431402

ARTICLE INFO	ABSTRACT
<i>Article History:</i> Received 16 <sup>th</sup> August, 2017 Received in revised form 29 <sup>th</sup> September, 2017 Accepted 07 <sup>th</sup> October, 2017 Published online 30 <sup>th</sup> November, 2017	The study was undertaken on the clinical cases of wounds in caprine presented at Teaching Veterinary Clinical Complex, Parbhani and area around the vicinity of Parbhani city. A total of 12 clinical cases of lacerated wounds in caprine were studied for the evaluation of 5% ointment of <i>Terminalia arjuna</i> compared with 5% povidone ointment. These clinical cases were divided in to two groups comprised of six cases in each group, irrespective of the type of wound, location, age, sex, breed and body weight. All the cases were observed carefully for the effect of both the treatment in each group. Clinico-
Key words:	<sup>-</sup> pathological observations were recorded on 0, 5 <sup>th</sup> and 10 <sup>th</sup> day, respectively. Haematological and biochemical estimations were carried out by collecting blood samples and serum on 0, 5 <sup>th</sup> and 10 <sup>th</sup> day
Wound healing, Terminalia arjuna, Caprine, Biochemical & Haematological, Histopathology & Histochemistry.	in each group. Microbiological estimation was carried out by collecting wound swab on 0, $5^{th}$ and $10^{th}$ day, respectively. Histopathological and histochemical study was carried out by collecting tissue samples of wound on 0, $7^{th}$ and $21^{st}$ day, respectively. The quality of wound healing was measured on the basis of reduction in wound area and wound contraction percentage. The mean values of percentage wound contraction percentage in group B was found statistically highly significant on day 5 and 10 on compared group A. Haematological values such as Hb, PCV, TLC, TEC and ESR were within normal physiological range, except eosinophil count was significantly increased on day 5 and day 10 in group B while monocyte count was decreased on day 5. However, in biochemical study the total serum protein values were decreased on day 5 which were within normal physiological range. Antimicrobial activity of <i>T. arjuna</i> ointment showed that there was decrease in microbial load in wounds treated on 0, $5^{th}$ and $10^{th}$ day compared to wounds treated with povidone ointment. Histopathological and histochemical observations revealed comparatively better results in wound healing with epithelialization, neovascularisation and collagen development, than povidone ointment treated group. From the above observations it concluded that 5% methanolic extract of bark of <i>T. arjuna</i> had better wound healing ability in caprine compared to 5% povidone ointment.

*Copyright*©2017, Acharya et al. This is an open access article distributed under the Creative Commons Attribution License, which permits unrestricted use, distribution, and reproduction in any medium, provided the original work is properly cited.

## **INTRODUCTION**

Now a day goat industry is developing in our country. A considerable number of surgical affections are found in goats and associated with defects that affect leather quality, performance or cause death (Bhuyan et al., 2008). Plants and their extracts have great potential in the management and treatment of wounds. Herbal medicine is based on the fact that plants contains natural substances that promote health and making illness less severe. Due to their traditional applicability, affordability and safety plants gained a reputed position in the area of wound management. There are many such herbal plants which promote wound healing. One such of that is Terminalia arjuna, large evergreen tree which is reputed for wound healing property. Terminalia arjuna can be used in the treatment of wounds, inflammation, coronary artery diseases, heart diseases and diabetes. Improvement in cardiac muscle function of the heart is the primary benefit of

*T. arjuna*. The flavonoid provides free antioxidant activity and vascular strengthening. The tannins provide significant increase in the tensile strength of incision wounds and increase in the percent reduction in wound size of excision wound (Rane and Mengi, 2003). Hence the present study was planned to find out wound healing activity of *Terminalia arjuna* in caprine.

## **MATERIALS AND METHODS**

The present study was conducted on 12 clinical cases of wound in caprine presented at Teaching Veterinary Clinical Complex, College of Veterinary and Animal Science, Parbhani as well as in and around vicinity of Parbhani city. In each group A and group B, 6 cases irrespective of type of wound, age, sex, breed, body weight, etc. In Group A, the wound area was flushed with normal saline and cleaned with cotton and then topically 5 % povidone ointment<sup>1</sup> was applied on 0, 5<sup>th</sup> and 10<sup>th</sup> day respectively. In Group B, the wound area was flushed with normal saline and cleaned with cotton and then

<sup>\*</sup>*Corresponding author:* Acharya, P. R. College of Veterinary and Animal Sciences, Parbhani 431402.

topically 5 % methanolic extract ointment of *Terminalia* arjuna was applied on 0, 5<sup>th</sup> and 10<sup>th</sup> day, respectively. *Terminalia arjuna* extract ointment was prepared in 5% (w/w) by mixing 5 gm. bark extract and 95 gm. of petroleum jelly.

### Quality of healing

Clinical observations of type of wound, etiology and location of wound with wound area changes, wound contraction, epithelization and scar formation were recorded on 0, 5<sup>th</sup> and 10<sup>th</sup> day of treatment. Quality of healing was assessed by recording wound contraction by tracing of graph paper on wound on 0, 5<sup>th</sup> and 10<sup>th</sup> day and it was calculated in Cm<sup>2</sup>. Percent wound contraction in both groups was calculated in all animals using following formula.

% of wound contraction = 
$$\begin{array}{c} X - Y \\ ----- \times 100 \\ X \end{array}$$

Where,

X = maximum wound area on 0 day Y = maximum wound area on 5<sup>th</sup> and 10<sup>th</sup> day

### Haematological estimations

Blood samples were collected in sterilized EDTA vials on 0<sup>th</sup>, 5<sup>th</sup> and 10<sup>th</sup> days of treatment. Haematological parameters such as Haemoglobin, Packed Cell volume, Total leukocyte count, Total erythrocyte count, Differential leukocyte count and Erythrocyte sedimentation rate were studied.

#### **Biochemical estimation**

The total serum protein (TSP) estimation was carried by collecting fresh blood samples on day 0,  $5^{th}$  and  $10^{th}$  of treatment.

#### **Evaluation of antimicrobial activity**

Swabs from wound surface were taken on 0<sup>th</sup>, 5<sup>th</sup> and 10<sup>th</sup> day for microbial studies. Total Viable Count (TVC) was calculated by using standard formula. TVC of swab samples was expressed as log CFU/cm<sup>2</sup>. Colonies were counted with the help of bacteriological colony counter and TVC of swab sample was calculated by using the following formula:

$$CFU/sq.cm = \frac{SC}{[n_1+(0.1 \times n_2)] \times D}$$

Where,

SC	=	Total number of colonies counted
$n_1$	=	No. of plates of lower dilution
$n_2$	=	No. of plates of higher dilution
D	=	Dilution factor

### Histopathological and Histochemical Studies

On day 0, 7<sup>th</sup> and 21<sup>st</sup> from both group A and group B wound tissue samples were collected for histopathological and histochemical studies. For histopathological changes taking place during the healing process, sections were subjected to routine Haematoxylin & Eosin (H & E) stain while Periodic

Acid Schiff (PAS) and Van Gieson's (VG) staining protocol for observation of histochemical changes to assess the wound healing.

### **RESULTS AND DISCUSSION**

During the study period it was observed that from both the group A and group B, all of 12 cases were lacerated wounds. Five wounds were located on thigh region, two wounds on thorax region, two wounds on neck region, one wound close to stifle joint, one wound on knee joint and one wound on fetlock joint. Etiology of wounds in 9 cases were due to dog bite, 2 cases were of trauma and 1 was caused by accident due to automobile injury. Marked reduction in size of fresh wounds were observed compared to infected wounds. The involvement of deeper tissue in wounds like muscle and joint were responsible for delayed healing compared to superficially located wounds. Similar findings were reported by Bhat (2012) while studying the clinical evaluation of Cissus quadrangularis on wound healing in caprine and Singh (2016) while studying the effect of platelet rich fibrin on wound healing in caprine. The quality of wound healing was measured on the basis of reduction in wound area % and percentage wound contraction in both group A and group B on day 0, 5<sup>th</sup> and 10<sup>th</sup> post treatment. Reduction in wound area % and rate of wound contraction in group B was found statistically highly significant on day 5 and day 10 compared to group A. Devi et al. (2012) while studying wound healing activity of Terminalia arjuna in albino Wistar rats observed that groups of rats pre-treated with ethanolic extract of T. arjuna showed more significant difference from control group. The Mean  $\pm$  S.E. values of haemoglobin, packed cell volume, total leukocyte count, total erythrocyte count, erythrocyte sedimentation rate does not shown any significant difference in both group A and group B on day 0, 5 and 10 post treatment. In differential leukocyte count it was observed that neutrophil and lymphocyte count were not shown any significant difference while eosinophil and monocyte count were changed significantly on 5<sup>th</sup> and 10<sup>th</sup> day. Anumol et. al., (2012) studied haemato-biochemical alterations in goats infected with coccidiosis and observed non significant increase in oesinophil in coccidia infected goats. No basophils were observed in both group A and group B on 0, 5<sup>th</sup> and 10<sup>th</sup> day post operative. The obtained results were within normal physiological range, which were similar to observations recorded by Thosar (2011), Bhat (2012) and Singh (2016).

The TSP (gm/dl) values of animals from both group A and group B were decreased on day 5 with high significance and again it was increased non significantly on day 10 in group A while steady non significant decrease were observed in group B. All the values were within normal physiological range except in group A on day 5 which was decreased below the normal TSP range in goat. Similar findings of TSP were encountered by Thosar (2011) while studying wound healing in bovine and he commented that it could be due to the disturbances in protein metabolism. Ahmed et al. (2015) observed the TSP levels in goats suffering from gastrointestinal parasitism in Jaipur district of Rajasthan. Results indicated that there was significant decrease in total protein and albumin level was observed in infected goats in comparison to healthy animals. The mean  $\pm$  S.E. values of TVC (log  $CFU/cm^2$ ) in animals of group A and group B were observed consistent decrease on day 5 followed by day 10.

S. No.	Parameters	Day 0		Day 5		Day 10	
		Group A	Group B	Group A	Group B	Group A	Group B
1.	Wound area (%)	0±0.00	0±0.00	79.68±5.10	57.22±4.58	56.94±7.82	38.14±11.80
2.	Wound Contraction (%)	$0\pm0.00$	$0\pm0.00$	20.30±5.10	42.76±4.58	42.21±8.03	61.85±11.80
3.	Haemoglobin (g%)	8.83±0.20	9.10±0.36	8.86±0.20	9.03±0.38	8.86±0.20	8.96±0.38
4.	PCV (%)	27±1.43	26±1.03	27.33±1.33	25±1.12	27.33±1.33	25±1.12
5.	TLC ( $\times 10^3/\mu l$ )	9.31±0.44	9.4±0.25	$10.41 \pm 0.48$	$10\pm0.45$	8.6±0.84	8.78±0.39
6.	TRC (×10 <sup>6</sup> / $\mu$ l)	11.19±1.20	12.11±0.90	$11.31 \pm 1.01$	12.05±1.06	11.33±1.04	12.09±0.99
7.	ESR (mm/24hr)	2.23±0.08	$2.16\pm0.10$	2.21±0.06	2.23±0.09	2.23±0.07	2.26±0.09
8.	DLC (%)						
a.	Neutrophil	43±0.96	41.5±0.71	43.16±0.60	41.83±0.30	42.5±0.67	41.66±0.49
b.	Lymphocyte	50.83±0.65	52±0.81	51.16±0.30	50.83±0.54	51.16±0.40	51.33±0.42
c.	Eosinophil	4.16±0.40	4.33±0.33	4.16±0.47	5.33±0.21	4.33±0.21	5±00
d.	Monocyte	2.16±0.30	2.16±0.16	1.5±0.22	2±0.25	2±0.25	2.16±0.30
9.	TSP (gm/dl)	6.65±0.17	$6.79 \pm 0.40$	4.89±0.39	6.30±0.38	5.19±0.34	5.44±0.43
10.	TVC(logCFU/cm <sup>2</sup> )	4.45±0.01	4.46±0.03	4.37±0.01	4.26±0.05	$3.29 \pm 0.00$	3.21±0.05

Table 1. Mean  $\pm$  S.E. values of parameters in animals of group A and group B on Day 0, 5 and 10

DAY 0



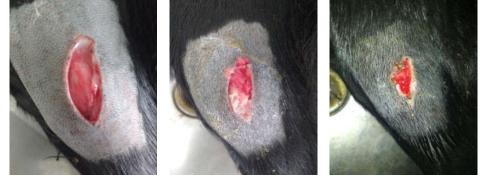

DAY 5

Group A on day 0, 5 and 10

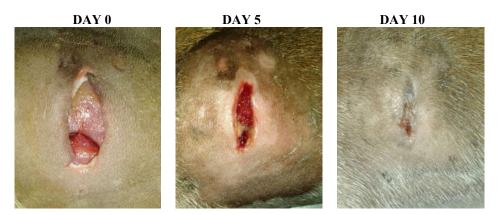

Group B on day 0, 5 and 10

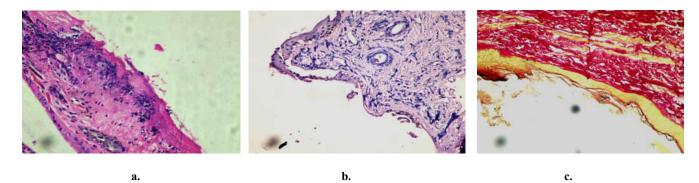

a. Note the distorted epithelium with infiltration of inflammatory cells (×100 H&E), b. Note the distorted epithelium with infiltration of inflammatory cells (×400 PAS), c. Note the broken and distorted superficial epithelial lining (×400 VG)

Showing histopathological and histochemical observations on Day 0

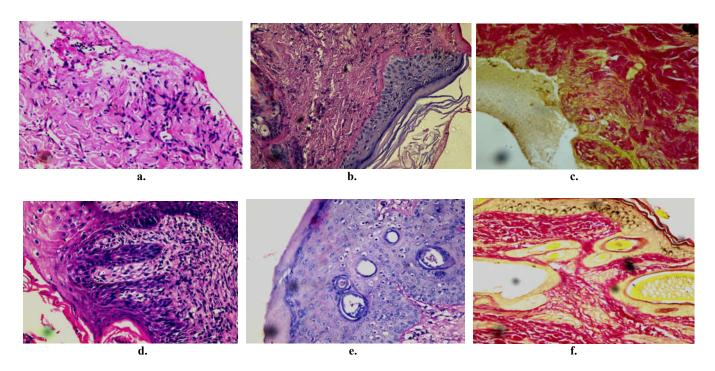

Group A: a. Note the minimal infiltration of inflammatory cells along with epithelialisation, granulation and fibrous tissue proliferation (×400 H&E), b. Note the minimal infiltration of inflammatory cells along with epithelialisation, granulation and fibrous tissue proliferation (×400 PAS), c. Note the minimal deposition of collagen and elastic fibre (×400 VG). Group B: d. Note infiltration of inflammatory cells along with epithelialisation, granulation and fibrous tissue proliferation (×400 H&E), e. Note the granulation and fibrous tissue proliferation and contraction with epithelialisation (×400 PAS), f. Note the epithelial lining regeneration with mild to moderate amount of collagen fibre and elastic fibre (×400 VG).

Showing histopathological and histochemical observations on Day 7

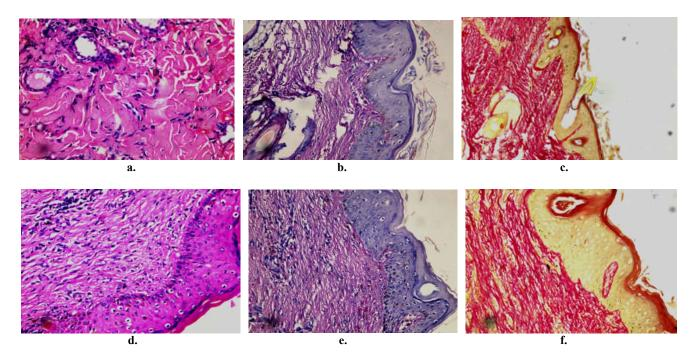

Group A: a. Note the inflammatory cell infiltration with neovascularisation and fibrous tissue proliferation (×400 H&E), b. Note the reparative organization of epithelium (×400 PAS), c. Note the completely developed epithelium in a healed wound (×400 VG).

Group B: d. Note the inflammatory cell infiltration in the newly developed portions of the wound with epithelisation (×400 H&E), e. Note the properly established epithelialisation with development of major layers of epithelium (×400 PAS), f. Note the properly developed epithelialisation with development of collagen and elastic fibres (×400 VG).

Showing histopathological and histochemical observations on Day 21

But the difference between mean TVC of group A and group B was non significant. This indicated the consistent antimicrobial activity of 5% methanolic extract of bark of *Terminalia arjuna*. The decrease in microbial load in wounds of group A can by attributed to application of povidone ointment on wound surface. Mandal *et al.* (2013) determined the antimicrobial activity of the methanolic *T. arjuna* bark extract using agar well diffusion method. The extract were tested against two Gram-positive *S. aureus, S. mutans* and two Gramnegative *E. coli and K. pneumonia,* human pathogenic bacteria. The results showed that the remarkable inhibition of the bacterial growth was against the tested organisms.

On day 0, cases from both the groups showed severe infiltration of inflammatory cells with minimal exudation at places, disrupted superficial epithelial lining, indicating lacerated wound involving major part of epithelium and partial dermal involvement. Histochemical observations did not reveal any evidence of epithelial lining regeneration with broken superficial epithelial lining. On 7<sup>th</sup> day, tissue biopsy samples from *T. arjuna* group revealed moderate inflammatory cells infiltration, granulation and fibrous tissue proliferation and contraction with epithelialisation. Initiation of epithelial lining regeneration, mild to moderate amount of collagen fibre and elastic fibre were observed with neovascularisation.

Tissue biopsy samples collected from T. ariuna group on day 21<sup>st</sup> showed properly established epithelialisation, which was evidenced by development of major layers of epithelium. The healed portions treated wound was with marked neovascularisation and minimal inflammatory cell infiltration. In group A, organization of epithelium was observed. There was neoangeogenesis with inflammatory cell infiltration in the newly developed portions of wound. Rane and Mengi (2003) recorded similar observations using *T.arjuna* bark on incision and excision wounds in rats and revealed that tannins were the important phytoconstituent responsible for wound healing mainly due to their astringent and antimicrobial property. Sayed (2016) observed the histochemical changes on wound healing in goats on day 0 and 21st using VG staining protocol and revealed that there was abundant, well arranged collagen formation with complete epithelization exhibiting better healing in Euphorbia hirta treated group compared with Balanites aegyptica group showing greater efficacy in wound healing.

### Summary and Conclusion

The *T. arjuna* ointment on wound had a significant effect on rate of wound healing and contraction of wound as compared to povidone ointment treated group. Location of wound and wounds involving deeper tissue like muscle appeared to be the main factor for healing process. Reduction in wound area % and rate of wound contraction in group B was found statistically highly significant on day 5 and day 10 compared to group A. The values of haemoglobin, packed cell volume, total leukocyte count, total erythrocyte count, erythrocyte sedimentation rate and differential leukocyte count except eosinophil and monocyte does not shown any significant difference both group A and group B on day 0, 5 and 10 post

treatment. The TSP (gm/dl) values were decreased on day 5 with high significance and again it was increased non significantly on day 10 in group A while steady non significant decrease was observed in group B. The values of TVC were shown consistent decrease on day 5 followed by day 10. Histopathological and histochemical changes were observed by collecting tissue biopsy samples on day 0, 7<sup>th</sup> and 21<sup>st</sup> and evaluated for wound healing activity on wounds treated with T. arjuna ointment and povidone ointment. The wounds treated with 5% T. arjuna ointment were showed comparatively better results in wound healing with collagen epithelialization, neovascularisation and development, than povidone ointment treated group.

## REFERENCES

- Ahmed A., M. A. Dar, A. A. Bhat, B. Jena, G. K. Mishra and R. P. Tiwari, 2015. Study on haemato-biochemical profile in goats suffering from gastrointestinal parasitism in Jaipur district of Rajasthan, *Livestock Science*, 6: 52-55.
- Anumol J., P. V. Tresamol, K. Vinodkumar and M. R. Saseendranath, 2012. Haemato biochemical alterations in goats infected with cocccidiosis, *Tamilnadu J. Veterinary* & Animal Sciences, 8(3), 163-165.
- Bhat M. A. 2012. Clinical evaluation of *Cissus quadrangularis* on wound healing in caprine. Unpublished M. V. Sc. thesis submitted to Maharashtra Animal and Fishery Sciences University, Nagpur.
- Bhuyan A. A. M., M. M. Rehman, M. A. Hashim, M. K. Islam, M. N. Islam and A. Islam, 2008. Role of omentum in wound healing of goats. The Bangladesh Veterinarian 25(1): 1-8.
- Devi H., S. Jothi, I. Singh, V. Subramaniyan, G. Silvarajah, S. Kaur and Y Annamalai, 2012. Wound healing activity of *Terminalia arjuna* in albino wistar rats. *International Journal of Phytopharmacology*, 3(3), 234-240.
- Mandal S., A. Patra, A. Samanta, S. Roy, A. Mandal, T. D. Mahapatra, S. Pradhan, K. Das and D. K. Nandi, 2013. Analysis of phytochemical profile of *Terminalia arjuna* bark extract with antioxidative and antimicrobial properties, *Asian Pac J. Trop Biomed.*, 3(12), 960-966.
- Rane M. M. And S. A. Mengi, 2003. Comparative effect of oral and topical application of alcoholic extract of *Terminalia arjuna* bark on incision and excision wounds in rats. *Fetoterapia*, 74, 553-558.
- Sayed M. A. 2016. Clinical efficacy of *Euphorbia hirta* and *Balanites aegyptica* ointments on wound healing in caprine. Unpublished M. V. Sc. thesis submitted to Maharashtra Animal and Fishery Sciences University, Nagpur.
- Singh A. K. 2016. Clinical evaluation of platelet rich fibrin on wound healing in caprine. Unpublished M. V. Sc. thesis submitted to Maharashtra Animal and Fishery Sciences University, Nagpur.
- Thosar S. R. 2011. Clinical evaluation of silver sulfadiazine and acriflavin on wound healing in bovine. Unpublished M. V. Sc. thesis submitted to Maharashtra Animal and Fishery Sciences University, Nagpur.