

Available Online at http://www.journalajst.com

ASIAN JOURNAL OF SCIENCE AND TECHNOLOGY

Asian Journal of Science and Technology Vol. 08, Issue, 11, pp.6732-6735, November, 2017

RESEARCH ARTICLE

A RETROSPECTIVE STUDY EVALUATING FOCAL NODULAR HYPERPLASIA AND REGENERATIVE NODULAR HYPERPLASIA IN PEDIATRIC MALIGNANCIES

^{*,1}Eugenio Rossi, ²Maria Pignatiello, ¹Luisa Castelli, ²Angela Barbieri, ³Rosanna Mamone, ²Salvatore Cappabianca and ¹Massimo Zeccolini

¹USD Radiology and Ultrasound P.O. Pausilipon -AORN Santobono –Pausilipon, Italy ²Section of Radiology and Radiotherapy, Department of Clinical and Experimental Medicine "F. Magrassi- A. Lanzara", Luigi Vanvitelli University. ³UOC of General Radiology P.O. Santobono -AORN Santobono- Pausilipon

ARTICLE INFO	ABSTRACT
Article History: Received 11 th August, 2017 Received in revised form 09 th September, 2017 Accepted 15 th October, 2017 Published online 30 th November, 2017	Introduction: Primitive liver tumors represent 0.3-2% of all pediatric tumors, of which malignancies account for approximately 75%. Benign liver neoplasms include, though rare, focal nodular hyperplasia (FNH) and nodular regenerative hyperplasia (NRH). In recent years, a growing number of cases of FNH and NRH have been incidentally diagnosed during the follow-up of patients undergoing chemotherapy and/or radiotherapy for non-hepatic primitive tumors, representing a differential diagnosis with metastatic relapse of the primitive disease. Methods: Our paper represent a retrospective review of children 16< years of age with diagnosis of NPH and FNH part of the primitive for the primitive tumors.
<i>Key words:</i> Focal nodular hyperplasia (FNH), Nodular regenerative hyperplasia (NRH), Liver tumors, Children.	- NRH and FNH performed at our Department (Radiology Unit- Santobono Pausllipon), discovered during routine examination. Results: 12 patients had a diagnosis of FNH and NRH. in 10 (83%) patients were diagnosed with FNH, while in 2 (17%) of NRH. In 11 cases (91%) imaging was concluded. In only one case (9%) it was necessary to perform biopsy in order to diagnose FNH. Conclusion: In our experience, according to reports in the literature to date, CT and MRI were the most appropriate imaging techniques for the characterization of these liver lesions. A regular follow-up with US and MRI is recommended to monitor the evolution of liver diseases.

Copyright©2017, *Eugenio Rossi et al.* This is an open access article distributed under the Creative Commons Attribution License, which permits unrestricted use, distribution, and reproduction in any medium, provided the original work is properly cited.

INTRODUCTION

Primitive liver tumors represent 0.3-2% of all pediatric tumors, of which malignancies account for approximately 75%, with a higher incidence of hepatoblastoma below 5 years (Mueller et al., 2006). Benign liver neoplasms include infant hemangioendothelioma, adenoma, mesenchymal hamartoma, focal nodular hyperplasia, regenerative nodular hyperplasia and benign biliary tumors. In recent years, a growing number of cases of FNH and NRH have been incidentally diagnosed during the follow-up of patients undergoing chemotherapy and or radiotherapy for non-hepatic primitive tumors, / representing a differential diagnosis with metastatic relapse of the primitive disease. We reported a case series of FNH and NRH discovered in children after the treatment for malignancies at a single istitute (Radiology Unit at Santobono Pausllipon).

MATERIALS AND METHODS

Our paper represent a retrospective review of children < 16 years of age with diagnosis of NRH and FNH performed from

*Corresponding author: Eugenio Rossi, USD Radiology and Ultrasound P.O. Pausilipon -AORN Santobono – Pausilipon, Italy. 2010-2016 at our Department, discovered during routine examination with adbominal US or CT. All children had been treated with chemotherapy and / or radiotherapy for extraepathic malignancies: 3 neuroblastoma, 2 Ewing sarcoma, 4 Nefroblastoma, 1 Rhabdomyosarcoma, 1 Lymphoma, 1 small bowel sarcoma. 8 patients were female, and 4 patients were male. During the follow up, all patients underwent US, TC and in selected cases, MRI was performed.

RESULTS

12 patients had a diagnosis of FNH and NRH. In 10 cases (83%) patients were diagnosed as FNH, while only 2 cases (17%) of NRH. In 11 patients (91%) imaging was conclusive. In one case (9%) it was necessary to perform biopsy in order to diagnose FNH. None of the patients had clinical, laboratory and other radiographic signs of primitive disease progression (Table 1). All patients present multiple focal liver lesions, small in size. Adominal Doppler Ultrasound showed different echo patterns (hypoechoic, isoechoic, hyperechoic lesions), no calcifications and it not provide a definitive diagnosis.

Primitive tumor	Sex	Major symptoms	Time interval after treatment (months)	Diagnostic tool	Diagnosis	Follow up
Neuroblastoma	F	None	48	Radiology	FNH	Stable
S.Ewing	F	None	48	Biopsy	FNH	Stable
Wilms tumor	М	None	36	Radiology	NRH	Stable
Lymphoma	М	None	48	Radiology	FNH	Stable
rhabdomyosarcoma	F	None	94	Radiology	FNH	Stable
Wilms tumor	F	None	94	Radiology	FNH	Regression
Wilms tumor	F	None	72	Radiology	NRH	Stable
Wilms tumor	F	None	36	Radiology	FNH	Stable
Small Bowel Sarcoma	М	None	48	Radiology	FNH	Stable
Neuroblastoma	М	None	48	Radiology	FNH	Stable
Neuroblastoma	F	None	58	Radiology	FNH	Stable
S.Ewing	F	None	24	Radiology	FNH	Stable

Table 1. Description of main features evaluated in children after treatment for malignancies

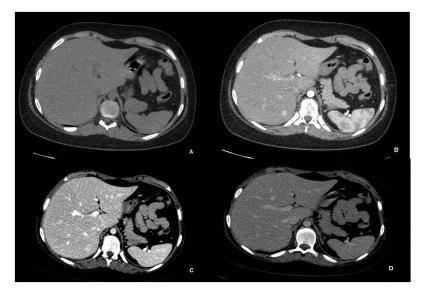

Fig. 1. Abdominal CT axial scan images (A-B-C-D): a hepatic lesion not visible on unenhanced image, but it has intense enhancement on the arterial phase, becoming isodense in portal venous and delayed phase

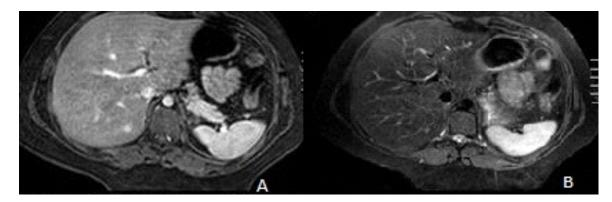

Fig. 2. Abdominal MRI axial images (A -THRIVE, B- STIR RT after contrast agent injection): the lesion shows a slight high signal intensity on early images and isosignal on delayed phase

On CT evaluation, frequent findings which contributed to diagnosis of FNH were: iso-hypodense nodular lesions on basal scan, with an enhancement homogeneous in arterial and early portal phase, becoming isodense in the delayed phases (Fig. 1). On MRI, we found the preponderance of multiple isointense/ slightly hypointense lesions on T1 weighted images, weakly hyperintense in T2 weighted images. After contrast agent injection they appeared homogeneous hyperintense compared to the liver parenchima on arterial images and slightly hyperintense / isointense on portal and delayed phases. None of the lesions, given its small size, had the central scar (Fig. 2).

In the cases of NRH, CT showed nodular lesions small in size, hypoattenuating to the normal liver, remaining isodense or hypodense in both arterial and portal venous phases. On MRI they were slightly hyperintense on T1 weighted images, weakly hypointense in T2 weighted images. After contrast agent injection they showed the absence of arterial enhancement and a portal enhancement similar to normal parenchyma (Fig. 3). Only in one case it was necessary to perform biopsy to make a diagnosis of FNH, because the lesion showed a rapid washout on enhanced CT images in delayed phases, placing doubts on the possible presence of liver metastases.

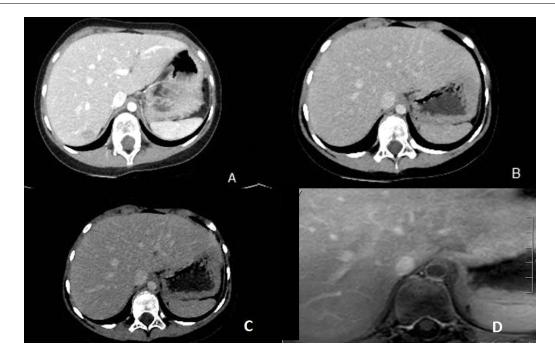

Fig. 3. A-B-C abdominal CT axial scan images : on CT images lesion regenerative nodule appears hypoattenuating and it remains isodense in both arterial and portal venous phased. D: abdominal MRI axial images (THRIVE after contrast agent injection) the nodule presents enhanced similar to normal liver parenchima on delayed image

During the follow up, no alteration of hepatic function and no modifications of lesions were seen in 11/12 children. In one case of FNH diagnosis, the regression of the lesions was observed.

DISCUSSION

Focal nodular hyperplasia (FNH) and nodular regenerative hyperplasia (NRH) are benign liver lesions, which may be rarely found in children. Edmondson was the first to describe FNH in 1958 (Edmondson, 1958); it represented 2-7% of all pediatric hepatic neoplasms, with a female predominante (Tomlinson and Finegold, 2002; Luciani et al., 2002). The pathogenesis is still largely unknown, depending in part by a hyperplastic response of liver cells to local vascular disorders (thrombosis, vasculitis, increased blood flow after chemotherapy) (Rebouissou et al., 2008). The majority of children are asyntomatic; possible clinical manifestastions are non specific, such as palpable abdominal mass and abdominal pain. According to literature, multiple FNH lesions are found in children with a history of malignancy, and often without central scars (Towbin et al., 2011).

Histological findings are: unusual architecture, bile duct proliferation and vascular malformations. On US, FNH appearance homogeneous mass with variable echogenicity and a stellate hyperechoic central scar, while on unenhanced CT scan it is iso/slightly hypodense mass to the surrounding liver parenchyma, and has a hypoattenuating central scar. Lesions have a characteristic pattern of enhancement, homogeneously in the arterial and early portal venous phases, thanks to its arterial supply, and becomes isoattenuating to the liver in the late portal venous and delayed phases. The stellate scar appearce hypoattenuating on early contrast-enhanced images and it has enhancement on delayed phases. On MRI images, FNH lesions are homogeneous and isointense/slightly hypointense to the liver on T1-weighted images and isointense/slightly hyperintense on T2-weighted images. The central scar appears most frequently hypointense on T1weighted images and hyperintense on T2-weighted images.

On enhanced MRI the lesions are hyperintense to the liver in the arterial phase and rest slightly hyperintense or isointense to the liver in the portal venous phase. The central scar, in general, has enhancement during the delayed images. FNH lesions have a high signal intensity long after other liver lesions have washed-out allowing a differential diagnosis between FNH and metastases (Liliana Chiorean et al., 2015). Nodular regenerative hyperplasia (NRH) is first defined by Steiner in 1959 (Steiner, 1959). It is a rare benign lesion of the liver due to vascular alterations lead to atrophy, followed by compensatory re generation. NRH cases represented 2.1% of liver tumors from birth to two years of age (Stocker, 2001). Histopathological findings are diffuse regenerative micronodular transformation of the liver, without fibrosis or minimal in the perisinusoidal or periportal areas on reticulin staining. Nodules are usually between 1-3 mm in diameter, causing portal hypertension in non-cirrhotic young patients (Hartleb et al., 2011). On US evaluation, NRH lesions are homogeneous hypo-isoechoic often not visible, due to their small size or isoechogenicity. On CT images, regenerative nodules are usually hypoattenuating to the normal liver, rarely isoattenuating. After intravenous iodinated contrast administration, the lesions usually do not enhance, remaining isodense or hypodense in both arterial and portal venous phases. This important feature distinguishes NRH from FNH. On MRI pre-contrast images, regenerative nodules are frequently slightly hyperintense on T1- weighted images, while On T2-weighted images, the lesions are iso-hypointense to normal liver. The NRH lesions show contrast enhancement preferentially in the portal venous phase, similar to normal liver parenchyma (Chung et al., 2010; Zech et al., 2007). FNH has no probability of malignant trasformation, while complications are rare, such as rupture, necrosis and hemorrhage. It may have also spontaneous improvement or a complete remission (Okada et al., 2006; Di Stasi et al., 1996). Resection is indicated in cases of voluminous messes or symptomatic children (Weimann et al., 1997). In cases of NRH diagnosis, follow up is necessary due to possible complications as portal hypertension.

Conclusion

Children with a history of malignancy may develop FNH and NRH during follow-up in a time period varying from the cessation of therapy, thus imposing a differential diagnosis with liver metastatic recurrence of the primary disease. In our experience, according to reports in the literature to date, CT and MRI were the most appropriate imaging techniques for the characterization of these liver lesions, avoiding biopsy which, however, is not free of complications. A regular follow-up with US and MRI is recommended to monitor the evolution of liver diseases.

REFERENCES

- Chung, E.M., Cube, R., Lewis, R.B., Conran, R.M. 2010. From the archives of the AFIP: Pediatric liver masses: radiologic-pathologic correlation part 1. Benign tumors. *Radiographics*. 30:801–826.
- Di Stasi, M., Caturelli, E., De Sio, I., Salmi, A., Buscarini, E., Buscarini, L. 1996. Natural history of focal nodular hyperplasia of the liver: an ultrasound study. *J Clin Ultrasound*. 24:345–350.
- Edmondson, H.A. 1958. Tumors of the liver and intrahepatic bile ducts. In: Edmondson HA, editor. Atlas of tumor pathology. Washington DC: Armed Forces Institute of Pathology.
- Hartleb, M., Gutkowski, K., Milkiewicz, P. 2011. Nodular regenerative hyperplasia: evolving concepts on underdiagnosed cause of portal hypertension. *World J Gastroenterol.* 17:1400–1409.
- Liliana Chiorean, *et al.* 2015. Benign liver tumors in pediatric patients Review with emphasis on imaging features. *World J Gastroenterol.* Jul 28; 21(28): 8541–8561.

- Luciani, A., Kobeiter, H., Maison, P., Cherqui, D., Zafrani, E.S., Dhumeaux, D., Mathieu, D. 2002. Focal nodular hyperplasia of the liver in men: is presentation the same in men and women? Gut. 50:877–880.
- Mueller, B.U., Lopez-Terrada, D., Finegold, M.J. 2006. Tumors of the liver. In: Pizzo PA, Poplack DG, editors. Principles and practice of pediatric oncology. Philadelphia, PA: Lippincott; p. 888–904.
- Okada, T., Sasaki, F., Kamiyama, T., Nakagawa, T., Nakanishi, K., Onodera, Y., Itoh, T. and Todo, S. 2006. Management and algorithm for focal nodular hyperplasia of the liver in children. *Eur J Pediatr Surg.*, 16:235–240.
- Rebouissou, S., Bioulac-Sage, P., Zucman-Rossi, J. 2008. Molecular pathogenesis of focal nodular hyperplasia and hepatocellular adenoma. *J Hepatol.*, 48:163–170.
- Steiner, P.E. 1959. Nodular regenerative hyperplasia of the liver. Am J Pathol., 35:943–953.
- Stocker, J.T. 2001. Hepatic tumors in children. *Clin Liver Dis.*, 5:259–81.
- Tomlinson, G.E., Finegold, M.J. 2002. Tumors of the liver. In: Pizzo PAP, editor. Principles and practice of pediatric oncology. Philadelphia: Lippincott; pp. 847–864.
- Towbin, A.J., Luo, G.G., Yin, H., Mo, J.Q. 2011. Focal nodular hyperplasia in children, adolescents, and young adults. *Pediatr Radiol.*, 41:341–349.
- Weimann, A., Ringe, B., Klempnauer, J., Lamesch, P., Gratz, K.F., Prokop, M., Maschek, H., Tusch, G., Pichlmayr, R. 1997. Benign liver tumors: differential diagnosis and indications for surgery. *World J Surg.*, 21:983–90; discussion 990-1.
- Zech, C.J., Seiderer, J., Reinisch, W., Ochsenkuhn, T., Schima, W., Diebold, J., Wrba, F., Reiser, M.F., Schoenberg, S.O. 2007. Thioguanin-induced nodular regenerative hyperplasia of the liver-ROC analysis of different MR techniques. *Eur Radiol.*, 17:1898–1905.
